



JOURNAL OF RESPIRATORY DISEASES

ISSN NO: 2642-9241

Review

DOI: 10.14302/issn.2642-9241.jrd-18-2499

Lung Cancer and Isolated Adrenal Metastases: Different Disease?

Rodrigo A. S. Sardenberg^{1,*}, Riad N. Younes², Marcos André Costa³, Carlos Henrique A. Teixeira³

¹Chief of Thoracic Surgery, Hospital Paulistano, Americas Serviços Médicos São Paulo, Brazil ²Director of Oncology Department, Hospital Alemão Oswaldo Cruz, São Paulo, Brazil ³Clinical Oncology Department, Hospital Alemão Oswaldo Cruz, São Paulo, Brazil

Abstract

Distant metastases generally indicate disseminated disease and the standard treatment for these patients is palliative chemotherapy. Retrospective series showed that selected patients with metastatic lung cancer and a solitary extrathoracic disease could be effectively treated with curative intention by resection of both primary tumor and the single site of metastatic disease.

According to current data, adrenalectomy might be considered as an alternative option for patients with isolated adrenal metastases. Significant morbidity and mortality may be happened by these procedures, and a cautious analysis of pros and cons should be discussed with the patient.

We present a review of the literature and updated recommendations focusing lung cancer with solitary adrenal metastasis.

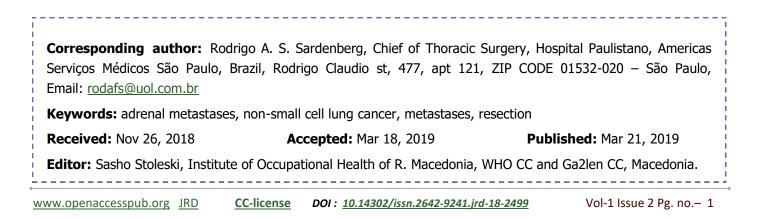



Introduction

Isolated adrenal metastasis are reported in 1,6 -3,5% of patients with primary non-small cell lung cancer (NSCLC), presenting with resectable tumors, and it increases up to 40% as the disease progresses^{1,2}.

The setting of distant metastasis generally indicates disseminated disease and the standard treatment for these patients is palliative chemotherapy. Retrospective series suggest that some stage IV non-small-cell-lung cancer (NSCLC) patients with a solitary synchronous/metachronous extrathoracic metastatic disease ("micrometastatic disease") might be cured by resection of both primary tumor and isolated metastases^{2,3}. Since 1982, when Twomey et al⁴ reported on prolonged survival after adrenalectomy, introducing the concept of curative management of patients with lung cancer and isolated adrenal metastases, many reports have addressed this topic and confirmed the feasibility of such approach.

Methods

We adopted a comprehensive assessment of the literature where studies published in English were included.

Studies on adrenal metastases and NSCLC were identified using Pubmed, (until December 2017) and the Cochrane Library (until December 2017).

The search words were: adrenal metastases, adrenal metastasectomy, adrenal metastases resection, surgery for adrenal metastases, non-small cell lung cancer adrenal metastases

To be considered to enter in this review, studies consisted of reviews and case series. Entry criteria for studies included: operative morbidity and mortality, type of resection, systemic therapy, primary tumor characteristics, disease free-interval, and adrenal nodules/ masses aspects. The surgical approach included unilateral or bilateral adrenalectomy.

The authors attempted to view adrenal metastasectomy as a surgical option for patients with adrenal nodules/masses resected – in patients with previous NSCLC diagnosed- also offering a critical review of this technique.

Results

The results of adrenal metastasectomy should be analyzed from the point of view according to the

critical factors that can affect survival. Such analysis results should also be grounded in reviews of studies in primary tumor characteristics, or in patients with bilateral or unilateral metastases, and synchronous or metachronous metastases in a sufficient number of patients.

Prognostic factors were reviewed in several series in order to show its influence alone or in combination for survival analysis and the description that best fits the selection criteria. The results from the collected data confirm that adrenal metastasectomy is a form of potential therapy for healing that can be safe with low mortality 5,6 .

According to the principles of oncological surgery, complete removal of all pulmonary foci is associated with increased survival. The data also suggest that the preoperative radiological work-up evaluation however, has higher accuracy with PET-CT ^{7,8}.

Laparoscopic resection can not always provide efficiency for the complete nodule/ mass removal ^{9,10}.

A limitation of this study lies in the fact that no evaluation of variables related to the biological behavior of different histological types (adenocarcinoma vs epidermoid carcinoma), which may explain the evolution of clinical metastases. Currently, adrenalectomy may be indicated for the or resection of metastases in patients specially with single nodules and metachronous metastases, after PET-CT evaluation^{20,21,25}.

The role of adrenalectomy is less evident in patients with bilateral and synchronous lesions, and in primary tumors with lymph node metastases^{25,28}.

Discussion

Isolated adrenal gland metastases found during staging work-up in patients with resectable lung cancer are rare in the pre- PET-CT era. Although, adrenal metastases might be higher due to the low accuracy of image to detect small tumors^{1,5,12}.

Direct lymphatic spread, via retroperitoneal channels, might be the main reason of adrenal metastasis⁵, which weakens the hematogenous spread hypothesis. This theory is based on the presumptions that ipsilateral adrenal metastases are lymphatic and thus, less advanced disease. The contralateral and/ or distant metastases might represent hematogenously







spread, or more advanced disease. Chemokines detected by immunohistochemistry, like CCR6, may be involved in higher propensity to the development of such metastasis³³. Identified as its receptor, high levels of CCL20 expression in adrenal metastasis is a molecular determinant for relapse at this particular site, supporting the "seed and soil" theory⁵.

Usually, the imaging screening used for diagnosis of adrenal metastasis are: CT scans (Figure 1), magnetic resonance imaging (MRI) and PET-CT. The sensitivity of PET-CT has conflicting results, being of 96% and with false-positive detection rate even for smaller masses (without swelling and not evident on CT or MRI) of only 4% as reported in some series^{8,9,18}. Another study confirms these findings, showing sensitivity and specificity of PET/CT for distant metastasis of 94% and 85%, respectively³¹.

Nevertheless, in another study, only 28 out of 39 (71.8%) patients who underwent adrenalectomy for suspect adrenal tumor by FDG-PET/CT confirmed metastasis. Ten of those were benign adenoma and one was a non-functional pheochromocytoma²⁹. Thus, FDG-PET/CT produced an unexpected high rate (28.2%) of false-positive results in this trial. Despite benign adenoma may mimicking metastasis and produce a positive preoperative FDG-PET/CT, history of primary lung malignancy and SUV max >2.65 were more commonly associated with metastasis in this paper (Figure 2).

PET-CT results for adrenal glands increases the likelihood of malignancy, but may only be considered indicative, not certainty of malignancy.

Adrenal biopsies (Figure 3) before adrenalectomy is useful in order to identify the nature of the lesion^{10,11,12}. Even with fine-needle aspirate is possible a diagnosis and also a successful molecular testing by next-generation sequencing in order to the identification of pathogenic alterations linked to available or developing targeted therapies³⁰.

There is limited understanding of the efficacy of surgical resection because of low incidence of isolated adrenal metastasis in patients with stage IV NSCLC. Some series showed that the time from diagnosis of primary lung cancer diagnosis of adrenal metastasis - disease-free interval (DFI) – is a prognostic factor ⁶. Synchronous metastases (Figure 4), defined as

a DFI of 6 months or less, has been associated with a poor prognosis.

It is not known why patients with metachronous metastases performed better. Certainly, patients in the synchronous group experience early morbidity/mortality due to lung tumor resection, and those with a metachronous metastases had already recovered from thoracic surgery. Also, theoretically, the biology of the tumors is different in those presenting as synchronous lesions tend to be more aggressive.

In one study, none of the 10 patients with synchronous metastasis survived beyond two years ⁷. A recent systematic review and pooled analysis performed in 13 retrospective studies (98 patients with adenocarcimoma and squamous cell carcinoma) from PubMed, Embase and Cochrane Library databases confirmed that patients with metachronous had a significantly better prognosis than synchronous metastasis (p < 0.05) ²⁷.

The results associated with surgical treatment between metachronous and synchronous metastasis is clinically relevant. For patients with a synchronous metastasis, the decision for an adrenalectomy depends on the definitive management of the primary lung cancer. As opposed to palliative chemotherapy alone, these procedures may result in a significant morbidity and mortality, and the decision should be discussed with the patient in a multidisciplinary setting. Node involvement decreased significantly the prognosis when identified (p < 0.05) and any further invasiveness must be discouraged.²⁷

Unfortunately, to date, there have been few reviews on this subject. Most studies analyze and report data combining synchronous and metachronous Others patients metastases. include with onlv alone synchronous or metachronous metastases (Table 1). Some publications with a high number of patients did not establish a statistically significant difference between these groups of patients ^{9,12,16,17}.

In one of this series, there was no difference in median disease- free survival (DFS amongst 72 patients who underwent synchronous adrenalectomy (9 months) versus metachronous (11 months) diseases $(p=0.79)^{17}$. A systematic review by Tanvetyanon and cols ¹⁶ including 114 patients, 42% underwent resection for synchronous metastases, and overall survival was





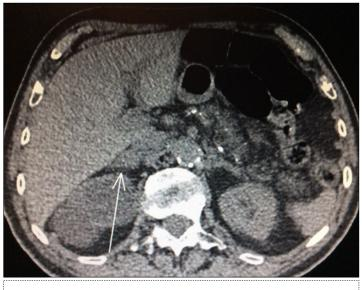

Figure 1. CT scan showing isolated right adrenal NSLC metastasis (Arrow)

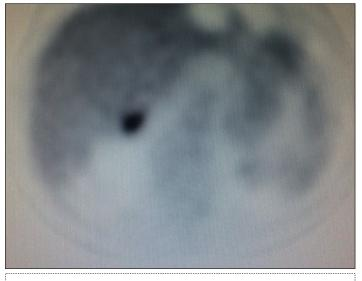

Figure 2. PET-CT with high uptake on right adrenal

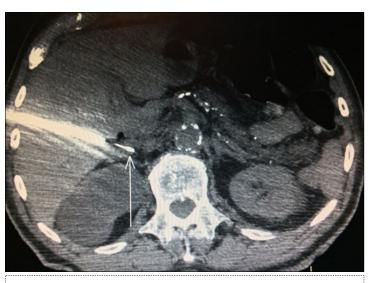

Figure 3. Right adrenal needle biopsy (arrow)





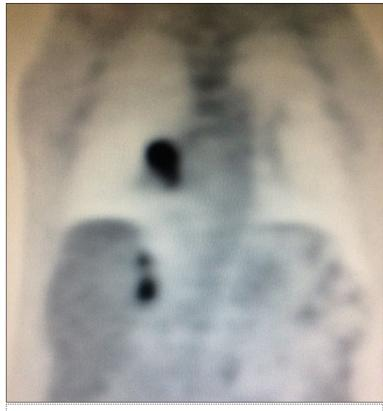

Figure 4. PET CT showing simultaneous uptake on right lung mass and 2 ipsilateral adrenal nodules.

Author	Year	No. patients	Survival (mo)	Survival (mo)
			Synchronous	Metachronous
Higashiyama	1994	9	9	17-40
Wade	1998	47	-	0.7-61
Bretcha-Boix	2000	14	-	8-16
Lucchi	2005	15	9-12	14-80
Mercier	2005	23	0.3-16	2-110
Pfannschmidt	2005	11	9-72	6-40
Porte	2001	43	-	-
Sebag	2006	16	1-68	24
Strong	2007	89	2-127	3-97
Moreno	2013	148	23	30
Romero	2014	29	-	-
Kawai	2014	10	9	25

www.openaccesspub.org JRD CC-license DOI: 10.14302/issn.2642-9241.jrd-18-2499





shorter in this group; however, for both groups, long-term survival was similar, with 25% of the patients estimated to be alive 5 years after surgery. Conversely to those data, a large retrospective series – including others histologies beyond NSCLC - by Moreno et al ²¹, the differences in overall survival between synchronous and metachronous were significant (P = .038). The same findings favoring metachronous versus synchronous adrenalectomy was seen in another study (p < 0.01). ²⁰

Tamura e cols reported recently the rare, but potentially fatal, occurrence of bilateral adrenal hemorrhage due to adrenal metastasis of lung cancer. This is an additional argument reinforcing the appeal for surgical approaches for oligometastatic diseases³². There have been only retrospective reports and reviews of patients undergoing resection of a primary NSCLC and solitary adrenal metastasis and the data are strikingly conflicting. In a review by Beitler et al.², there were synchronous adrenal metastases in 59% of patients; the lung primary tumor stage was I in 22%, II in 16%, and III in 43% of the patients. Surgical treatment of all lesions resulted in an average survival time of 24 months; with one third of the patients surviving five years. These results are superior to historic data regarding overall survival of metastatic lung cancer patients without driver oncogenes and who did not receive targeted therapies ³⁴.

The retrospective review of the Memorial Sloan-Kettering Cancer Center ³, suggests that the median survival time of patients treated with chemotherapy alone is approximately 8.5 months, but the overall survival of those treated with chemotherapy and surgical resection was 31 months. Barone et al. performed 18 adrenalectomies according to different therapeutic strategies, and benefit in survival was found in patients who underwent adrenalectomy. A statistically significant difference was found between adrenalectomy (p < 0.01), metachronous metastasis (p < 0.01), ipsilateral disease (p < 0.05) and overall survival ²⁰.

Aranda e cols advocate that adrenalectomy not only is feasible in the synchronous setting, but also is safe and must be done first, followed further by lung resection. This approach resulted in a disease-free survival at 2 years of 60%, 5-year overall survival of 30% and a median survival of 41.5 months in 108 laparoscopic adrenalectomies performed by this group ²³. However, synchronous bilateral adrenal metastases seem to have poorer survival (8 months survival) when compared to metachronous bilateral adrenal metastases (44 months survival) according to the outcomes based on two patients ¹⁶.

Luketich and Burt ³ indicated that excision significantly extended the survival period (31 months) compared with no excision (8.5 months) in metastatic cases of primary NSCLC. New techniques, like laparoscopic adrenalectomy, was also evaluated in such cases and pros and cons were associated with its use.

Laparoscopic adrenalectomy was not inferior to open adrenalectomy regarding safety and the anticancer effect, and it has proven itself as a minimally invasive treatment in another study ¹⁸.

Adrenal metastases in both sides do not appear to be a contraindication for a more intensive treatment¹³. A case report was described in a patient with bilateral adrenal metastases who remained nine years free of disease after bilateral adrenalectomy ¹⁴. Nevertheless, few cases of surgical treatment of bilateral adrenal metastases were reported, perhaps due to primary adrenal insufficiency - after bilateral adrenalectomy - and/or the coexistence of multiple metastasis at other organs ¹⁹.

Conversely to the data showing benefit in outcomes of patients submitted to adrenalectomy, there are reports opposing that approach. A study performed between 2001 and 2015 in 22 out 1,302 patients with NSCLC and solitary adrenal metastasis who underwent adrenalectomy did not show any gain of survival compared to those undergoing nonsurgical treatment. With a median overall survival of 11 months and 1-year survival rate of 51.4% (p=0.209), these data do not support metastasectomy and primary radical resection since this approach did not improved the outcomes in this population 22 .

A multicenter study reported by Porte et al. ¹², reviewed 43 patients with solitary resectable adrenal metastasis who were treated for primary NSCLC during a 10-year period; the metastatic disease was synchronous in 21 patients and metachronous in 21 patients. All patients had the metastatic disease resected. With a mean follow-up of 23 months, 74% had died, 11% were alive with disease, and 14% had no



evidence of disease. They found no association between survival and TNM stage, tumor histology, adjuvant or neoadjuvant therapy, synchronous vs metachronous disease, and ipsilateral vs contralateral disease. A conclusion that long-term survival could be reached by surgical resection in few patients was the main thought of the authors. Gao e cols addressed the same points and histology and laterality did not impacted on prognosis as well.²⁷

We need to point out that none of the studies included were prospectively randomized between adrenalectomy or no adrenalectomy; maybe, the poor outcomes associated to palliative chemotherapy is difficult to conduct, since no long-term survival is expected in patients with advanced NSCLC.

The following criteria were proposed for the indication of adrenalectomy for the treatment NSCLC with isolated adrenal metastases: (1) primary lung cancer could be resected or cured by radical treatment, (2) metastasis restricted to the adrenal gland, (3) adrenal metastases had not invaded the surrounding organs, and (4) the size of the adrenal tumor did not exceed 10 cm ¹⁸.

Finally, a safe and feasible alternative for adrenalectomy are noninvasive methods for disease control. In a study, 31 patients were submitted to computed tomography (CT)-guided percutaneous microwave ablation (MWA) of unilateral adrenal metastasis from lung cancer (1.5 - 5.4 cm in diameter) ²⁵. The median local tumor progression-free survival time was 9 months. Only 5.6% of major complications (hypertensive crisis) were reported. Other trial evaluating the role of stereotactic ablative radiotherapy (SABR) in 43 individuals with adrenal metastasis showed a median time to local failure not reached and the 1-year freedom from local failure rate of 74% (9 failures were in field and 1 was marginal) 26 .

The indication of resection or non-surgical local therapy (SBRT or microwave) is feasible, but the biggest question imposed is the real validity of adrenal local control in the metastatic setting, while the most frequent cause of death is systemic progression. However, it is important to emphasize that there is a compelling new evidence from a randomized, multicenter phase 2 trial ³⁵ that shows a real gain in progression free survival for patients who had histological confirmation of stage IV

NSCLC with three or fewer metastatic disease lesions that receive local consolidative therapy ([chemo] radiotherapy or resection of all lesions) after first-line systemic therapy versus maintenance treatment alone, which could be observation only. In this article, 27,6% of the patients have the adrenal glands as the only site of disease. The median progression-free survival in the local consolidative therapy group was 11.9 months versus 3.9 months in the maintenance treatment group (hazard ratio 0.35 [90% CI0.18-0.66], log-rank p=0.0054); they also found that the addition of local consolidative therapy could delay the appearance of new lesions. Concerning the type of consolidative therapy done for adrenal metastasis were: surgery in 54,2%, stereotatic radiosurgery in 20,8% and external radiotherapy in 25%. The overall survival observed in the adrenal oligometastatic group were in line with other classical single site metastatic disease in witch local therapy are usually indicated (37,1 months -adrenal - ; 38,2 months - brain -; 37,4 months - contralateral lung metastase). Suggesting that the benefit of consolidation could extend beyond known sites of disease; these data corroborate the evidence of offering aggressive treatment in this setting and reinforces the idea of testing the biology of cancer first with chemotherapy, before doing an aggressive procedure. In the era of targeted therapy, when disease control and overall survival reached unprecedented rates in metastatic patients, it is worthy the discussion of methods for metastasis local control, particularly for patients in the oligometastatic setting, metachronous metastasis and negative node involvement.

Comparing this analysis along with molecular data, until now is not known if the prognosis of patients particularly with adrenal metastasis has any correlation with molecular alteration or any difference from those without involvement of this specific site as happens in case of bone metastasis and Kras mutation. In a study with 500 caucasian metastatic lung cancer patients (28.6% were Kras-mutated), a significantly higher tendency for intrapulmonary metastasis was identified in the Kras mutated group (35% versus 26.5%, p = 0.0125) compared to those with extrapulmonary ones ²⁸. In contrast, those with liver [17% versus 33% (p < 0.001)] and pleural dissemination [16% versus 33% (p = 0.02)] had lower Kras mutation incidence. In this analysis, 17.4% had adrenal gland metastasis, but no







relationship with Kras status and propensity to adrenal implants was observed in this study.

Adrenal metastasis control does not differ from the others, being necessary a cautious analysis case-by-case in order to improve quality of life and delay symptoms and the necessity to change therapy. The NCCN recommendation for localized treatment of isolated adrenal metastasis is grade 2B – that is, based on "lower-level" evidence; there is consensus that the intervention is appropriate³⁶.

Conclusion

Adrenalectomy should be considered as a therapeutic option for patients with isolated adrenal metastases, especially with metachoronous presentation.

Although the median survival in the adrenal metastases synchronous group is comparable to palliative chemotherapy in patients with advanced disease, there was an expected five-year overall survival of 25%.

Review of the literature suggests different outcomes in patients with ipsilateral vs. contralateral Adrenalectomy adrenal metastasis. should be considered as a therapeutic option for patients with isolated adrenal metastases, especially with metacoronary presentation. Although the median survival in the synchronous group of adrenal metastases is comparable to palliative chemotherapy in patients with advanced disease, there was an overall expected five-year survival of 25%. The review of the literature suggests a difference in the results of patients with ipsilateral adrenal metastasis vs. contralateral. However, the current guidelines of the National Comprehensive Cancer Network do not make a distinction in the treatment of adrenal metastasis based on laterality.

References

- Ettinghausen SE, Burt ME: Prospective evaluation of unilateral adrenal masses in patients with operable non-small cell lung cancer. J Clin Oncol. 1991 Aug;9(8):1462-66.
- Beitler AL, Urschell JD, Velagupudi SR, Takita H. Surgical management of adrenal metastasis from lung cancer. J Surg Oncol. 1998 Sep;69(1):54-57.

- Luketich JD, Burt ME. Does resection of adrenal metastasis from non-small cell lung cancer improve survival? Ann Thorac Surg. 1996 Dec;62(6): 1614-16.
- Twomey P, Montgomery C, Clark O: Successful treatment of adrenal metastasis from large-cell carcinoma of the lung. JAMA 1982 Aug; 248: 581-83.
- Onuigbo WI: Patterns of metastasis in lung cancers: A review. Cancer Res 1961 Oct; 21 (9):1077-85.
- Higashiyama M, Doi O, Kodama K, et al: Surgical treatment of adrenal metastasis following pulmonary resection for lung cancer: Comparison of adrenalectomy with palliative therapy. Int Surg 1994 Apr; 79(2):124-29.
- Lang BH, Cowling BJ, Li JY, Wong KP, Wan KY. High False Positivity in Positron Emission Tomography is a Potential Diagnostic Pitfall in Patients with Suspected Adrenal Metastasis. World J Surg. 2015 Aug;39(8): 1902-8.
- Lang BH, Cowling BJ, Li JY, Wong KP, Wan KY. High False Positivity in Positron Emission Tomography is a Potential Diagnostic Pitfall in Patients with Suspected Adrenal Metastasis. World J Surg. 2015 Aug;39(8): 1902-8.
- Mercier O, Fadel E, de Perrot M, et al: Surgical treatment of solitary adrenal metastases from non-small cell lung cancer. J Thorac Cardiovasc Surg 2005 Jul; 130(1):136-40.
- 10. Kim SH, Brennan MF, Russo P, et al: The role of surgery in the treatment of clinically isolated adrenal metastasis. Cancer 1998 Jan;82(2):389-94.
- Strong VE, D'Angelica M, Tang L, et al: Laparoscopic adrenalectomy for isolated adrenal metastasis. Ann Surg Oncol 2007 Dec; 14(12):3392 -400.
- Sebag F, Calzolari F, Harding J, et al: Isolated adrenal metastasis: The role of laparoscopic surgery. World J Surg 2006 May;30(5):888-92.
- Wade TP, Longo WE, Virgo KS, et al. a comparison of adrenalectomy with other resections for metastatic cancers. Am J Surg 1998 Mar; 175(3): 183-86.



- Porte H, Siat J, Guibert B, Lepimpec-Barthes F, Jancovici R, Bernard A, et al. Resection of adrenal metastases from non-small cell lung cancer: a multicenter study. Ann Thorac Surg 2001 Mar; 71 (3): 981-85.
- Lucchi M, Dini P, Ambrogi MC, et al: Metachronous adrenal masses in resected non-small cell lung cancer patients: Therapeutic implications of laparoscopic adrenalectomy. Eur J Cardiothorac Surg 2005 May;27(5):753-6.
- Heniford BT, Arca MJ, Walsh RM, et al: Laparoscopic adrenalectomy for cancer. Semin Surg Oncol 1999 Jun;16(4):293-306.
- Urschel JD, Finley RK, Takita H: Long-term survival after bilateral adrenalectomy for metastatic lung cancer: A case report. Chest 1997 Sep; 112(3): 848-50.
- Tanvetyanon T, Robinson LA, Schell MJ, Strong VE, et al. Outcomes of adrenalectomy for isolated synchronous versus metachronous adrenal metastases in non-small-cell lung cancer: A systematic review and pooled analysis. J Clin Oncol 2008 Mar; 26(7): 1142-47.
- Pfannschmidt J, Scholaut B, Muley T, et al. Adrenalectomy for solitary adrenal metastases from non-small cell lung cancer. Lung cancer 2005 Aug; 49(2): 203-7.
- Noriyasu K, Keiichi T, Takahiro Y,Yoshinobu M, Hidefumi S, Motoki Y. Yoshitaka F, Kenjiro K. Laparoscopic Adrenalectomy for Solitary Adrenal Metastasis From Lung Cancer. J Soc Laparoendoscopic Surgeons 2014 Jul; 18(3): 1-7.
- 21. Naohiro T, Tsutomu K ,Takaharu I ,Kazuaki K , Tomofumi Y , Hidenori K , Kiyoshi I. Long-term Survival after Surgical Treatment of Metachronous Bilateral Adrenal Metastases of Non-small Cell Lung Carcinoma. Am J Case Rep 2014 Oct;15: 444-46.
- Barone M, Di Nuzzo D, Cipollone G, Camplese P, Mucilli F. Oligometastatic non-small cell lung cancer (NSCLC): adrenal metastases. Experience in a single institution. Updates Surg. 2015 Dec;67(4):383-87.
- 23. Moreno et al. Adrenalectomy for solid tumor metastases: results of a multicenter European study. Surgery. 2013 Dec;154(6):1215-22



ZG. Ther Clin Risk Manag. 2017 Mar; 23(13):355-60.

- 25. Aranda P. e cols. Surgical treatment of lung cancer with synchronous adrenal metastases: Adrenalectomy first. Cir Esp. 2017 Feb;95(2): 97-101.
- 26. Lohinai Z. e cols. KRAS-mutation incidence and prognostic value are metastatic site-specific in lung adenocarcinoma: poor prognosis in patients with KRAS mutation and bone metastasis. Sci Rep 2017 Jan; 4(7):397-421.
- Men M. e cols. Short-Term Outcomes and Safety of Computed Tomography-Guided Percutaneous Microwave Ablation of Solitary Adrenal Metastasis from Lung Cancer: A Multi-Center Retrospective Study. Korean J Radiol. 2016 Nov-Dec;17(6): 864-873.
- Chance WW, Nguyen QN, Mehran R, Welsh JW, Gomez DR, Balter P, Komaki R, Liao Z, Chang JY. Stereotactic ablative radiotherapy for adrenal gland metastases: factors influencing outcomes, patterns of failure, and dosimetric thresholds for toxicity. Pract Radiat Oncol. 2016 Sep; 13. pii: S1879-8500 (16)30182-5. [Epub ahead of print].
- Gao XL, Zhang KW, Tang MB, Zhang KJ, Fang LN, Liu W. Pooled analysis for surgical treatment for isolated adrenal metastasis and non-small cell lung cancer. Interact Cardiovasc Thorac Surg. 2017 Jan;24(1):1-7. doi: 10.1093/icvts/ivw321. Epub 2016 Sep 23.
- Barone M, Di Nuzzo D, Cipollone G, Camplese P, Mucilli F. Oligometastatic non-small cell lung cancer (NSCLC): adrenal metastases. Experience in a single institution. Updates Surg. 2015 Dec;67(4):383-7.
- Lang BH, Cowling BJ, Li JY, Wong KP, Wan KY. High False Positivity in Positron Emission Tomography is a Potential Diagnostic Pitfall in Patients with Suspected Adrenal Metastasis. World J Surg. 2015 Aug;39 (8):1902-8.
- 32. Gleeson e cols. Lung cancer adrenal gland metastasis: Optimal fine-needle aspirate and touch preparation smear cellularity characteristics for successful theranostic next-generation sequencing. Cancer Cytopathol. 2014 Nov;122(11):822-32. doi: 10.1002/cncy.21464. Epub 2014 Jul 15.
- 24. Huang SH, Kong QL, Chen XX, He JY, Qin J, Chen



Fluorodeoxyglucose-positron-emission tomography/ computed tomography imaging for adrenal masses in patients with lung cancer: review and diagnostic algorithm. J Endourol. 2014 Jan;28(1):104-11.

- 34. Tamura k e cols. Bilateral adrenal hemorrhage due to adrenal metastasis of lung cancer. Nihon Hinyokika Gakkai Zasshi. 2013 Jan;104(1):17-21.
- 35. Raynaud CM, Mercier O, Dartevelle P, Commo F, Olaussen KA, de Montpreville V, André F, Sabatier L, Soria JC. Expression of chemokine receptor CCR6 as a molecular determinant of adrenal metastatic relapse in patients with primary lung cancer. Clin Lung Cancer. 2010 May;11(3):187-91.
- Sandler A e cols. Paclitaxel–Carboplatin Alone or with Bevacizumab for Non–Small-Cell Lung Cancer. N Engl J Med 2006 Dec; 355(24):2542-50.
- 37. Gomez D e cols. Local consolidative therapy versus maintenance therapy or observation for patients with oligometastatic non-small-cell lung cancer without progression after first-line systemic therapy: a multicentre, randomised, controlled, phase 2 study. The Lancet Oncology 2016;17(12): 1672- 82.
- *38.* Ettinger DS e cols. NCCN guidelines insights: non-small cell lung cancer, version 4.2016. J. Natl Compr Canc Netw. 2016 Mar; 14(3): 255-64.

