



JOURNAL OF CLINICAL AND DIAGNOSTIC PATHOLOGY

ISSN NO: 2689-5773

Research

Doi: 10.14302/issn.2689-5773.jcdp-21-3799

The Innermore Ossein- Enchondroma

Anubha Bajaj^{1,*}

¹Consultant Histopathologist

Abstract

Preface Frequently, benign bone tumours are an incidental discovery wherein clinical symptoms are contingent to tumour location and magnitude and manifest as localized pain, swelling, skeletal deformities or pathologic fracture. Radiographic imaging is a cogent methodology of discerning the neoplasms.

• •	Anubha Bajaj, Consultant Histopatholo 10027. Email: <u>anubha.bajaj@yahoo.co</u> j	ogist at A.B, Diagnostics at A-1, Ring Road, m
Keywords: enchondroma, Disease Pathogenesis		
Received: Apr 02, 2021	Accepted: Apr 15, 2021	Published: May 01, 2021
Editor: Qiping Dong, China.		





Freely Available Online

Preface

Benign bone tumours are a frequent, incidental discovery wherein clinical symptoms are contingent to tumour location and tumour magnitude. The neoplasms manifest on-site pain, localized swelling, skeletal deformities or pathological fractures. Radiographic imaging is a cogent methodology for discerning the neoplasms.

Enchondroma is a benign, lobulated neoplasm engendered from hyaline cartilage and is commonly discerned within medullary cavity of bones of endochondral origin. The neoplasm lacks a definitive pattern of genetic inheritance.

Disease Characteristics

Enchondroma is an intraosseous, cartilaginous neoplasm with an estimated prevalence of 3% of comprehensive bone tumours and around 13% of benign bone neoplasms. Enchondroma is usually represented as a solitary (70%), centric, metaphyseal neoplasm predominantly occurring within miniature, tubular bones of hands or feet or long bones such as femur or humerus although no site of tumour emergence is exempt. The neoplasm is exceptionally denominated within thumb or ribs [1,2].

Classically, enchondroma arises during the second decade between 15 years to 35 years although no age of disease emergence is exempt. Tumefaction may also appear within childhood. The neoplasm depicts an equivalent gender prevalence[1,2].

Enchondroma is frequently discerned within miniature tubular bones of the hand. Classically, enchondroma is situated within proximal metaphysis of proximal phalanx with a predilection for ulnar surface of the hand [1,2].

Expansible, medullary cartilaginous neoplasms may terminate in pathological fractures due to encroachment upon the cortical bone. Solitary enchondoma is accompanied by malignant transformation in around <1% instances. Malignant metamorphosis into a chondrosarcoma usually occurs following skeletal maturity [1,2].

Disease Pathogenesis

Tumefaction emerges from ectopic rests of growth plate cartilaginous cells or chondrocytes which proliferate, enlarge and persist during adulthood although further evolution ceases. A displaced growth plate may generate an enchondroma[1,2].

Enchondroma is associated with exceptional, sporadic, somatic mutations within isocitrate dehydrogenase-1 (IDH1) and isocitrate dehydrogenase-2 (IDH2) genes. Isocitrate dehydrogenase is an enzymatic component of tricarboxylic acid (TCA) cycle which converts isocitrate to alpha-ketoglutarate[1,2].

Mutations within IDH1 and IDH2 genes engender an enzymatic malfunction with consequently enhanced levels of onco-metabolite D-2-hydroxyglutarate (D-2-HG.). The molecule D-2-HG competitively inhibits alphaketoglutarate dependent enzymes[1,2].

Subsequent hyper-methylation of deoxyribonucleic acid (DNA) and modification of histones ensue which may influence cellular differentiation. Inhibited osteogenic differentiation of mesenchymal stem cells occurs on account of elevated D-2-HG levels arising due to genetic mutations within IDH1 and IDH2 genes. In essence, prohibition of osteogenic differentiation during skeletal configuration engenders the cartilaginous neoplasm [1,3].

Clinical Elucidation

Enchondroma is frequently associated with nonspecific clinical symptoms. Tumour discernment usually occurs due to a pathological fracture secondary to bone trauma with accompanying localized or generalized, radiating pain. Several neoplasms are incidentally discovered upon cogent radiographic imaging [3,4].

Majority of enchondromas commence within medullary fraction of bony diaphysis. The neoplasm generated within metaphyseal region demonstrate an extraneous cortical expansion. Enlarged lesions may engender a pathological fracture [3,4].

Histological Elucidation

On gross examination, enchondroma appears as a grey/blue, translucent, hypo-cellular, non-vascular neoplasm imbued with abundant hyaline cartilage. Besides, tumefaction may appear as a solid, well circumscribed, cartilaginous, pale blue tumefaction. Foci of myxoid change may be absent [3,4].

Characteristically, enchondroma is below < 5 centimetre magnitude although enlarged lesions can be considered benign when accompanying indeterminate or





Freely Available Online

atypical microscopic features are absent[4,5]. Enchondroma is composed of well-circumscribed nodules of benign hyaline cartilage. Incorporated chondrocytes demonstrate miniature, uniform, spherical nuclei with condensed chromatin. Bi-nucleate cells are infrequent [4,5].

Typically, chondroid matrix of an enchondroma depicts foci of punctate calcification. Tumour cell nuclei are fairly uniform. Mitotic figures are few. Extensively calcified enchondromas are associated with foci of endochondral ossification [4,5].

The neoplasm is configured of lobules of hyaline cartilage enveloped by perichondrium-encased bone. Tumefaction can be hyper-cellular with bi-nucleate tumour cells. Myxoid change, foci of calcification and endochondral ossification are discerned. Necrosis may ensue on account of avascular cartilaginous component. Tongues of bone appear to extend into subjacent cartilage demonstrating a sharply defined interface confined to the growth plate[4,5].

Benign, juxta-cortical enchondroma arising within miniature, tubular bones as the hand may be hyper-cellular and demonstrate cellular and nuclear atypia [5].

Distinction between benign cartilaginous lesions and atypical cartilaginous tumour or grade 1chondrosarcoma (ACT/CS1) can be challenging, Typically, benign cartilaginous lesions are hypo-cellular, in contrast to hyper-cellular atypical cartilaginous tumour or grade 1 chondrosarcoma [5,6]. Fig 1-8.

Differential Diagnosis

Enchondroma requires a distinction from conditions such as

Bone infarct which demonstrates a radiographic appearance akin to enchondroma. Preliminary lesions depict ghost marrow cells with pyknotic, basophilic nuclei, nucleated red cells, adipose tissue necrosis, focal calcification and necrotic bony trabeculae. Delayed stage exhibits peripheral granulation tissue, gradual layering of new bone upon necrotic bony trabeculae and collagen rimming with focal calcification [5,6].

Tuberculous dactylitis is associated with pain at initial presentation. Epithelioid cell granulomas are intermingled with focal areas of caseation necrosis and giant cell reaction. Langerhans giant cells may be discerned [5,6].

Epiphyseal dysplasia usually arises in neonates and children. Multiple joints are simultaneously incriminated. Epiphyseal cartilage is composed of multiple discreet units of chondrocytes segregated by clefts imbued with fibroblast like cells. The cartilaginous component is enveloped within a territorial capsule. Continuity of epiphyseal cartilaginous matrix is disrupted with generation of chondrons or mosaic of chondrocytes [5,6].

Low grade chondrosarcoma is a malignant neoplasm manifesting pain at initial presentation. Tumefaction erodes superficial bony cortex and depicts a significant myxoid metamorphosis. Enlarged tumours infiltrate bone marrow spaces and appear enmeshed with bony trabeculae. Tumour cells generate a cartilaginous matrix. Atypia may be focal. Intracytoplasmic hyaline globules are commonly discerned within the low grade variant. Columns of cuboidal cells are intermingled within a myxoid stroma [5,6].

Investigative Assay

On plain radiography, enchondroma depicts a varied appearance which is contingent to location and extent of tumour calcific deposits. The neoplasm may simulate a medullary bone infarct.

Typically, enchondroma appears as a welldefined, solitary defect confined to the metaphyseal region. Centrally situated lesions display wellcircumscribed areas of bone rarefaction with a circumscribing, expanded bone cortex, frequently within the diaphysis. Bone cortex is preserved although thinned out. Pathologic fractures may be discerned [7,8].

Juxta-cortical lesions appear as eccentric, well- demarcated, sub-periosteal, cortical defects. Miniature, flocculent foci of calcification are discerned. Upon radiography, tumour calcification appears as fine, punctate stippling although tumour calcification varies from punctate deposits to calcific rings. Enlarged tumours may engender endosteal scalloping associated with cortical expansion and thinning [7,8].

Centric neoplasms occur as well-circumscribed lesions with rarefaction of bone diaphysis and expanded bone cortex. Tumours with extensive calcification may simulate a bone infarct, islands of mature bone or a lytic lesion[7,8].





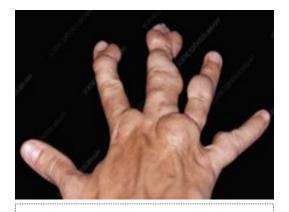

Figure 1. Enchondroma depicting skeletal deformity with tumour nodules confined to small tubular bones of the hand [10].

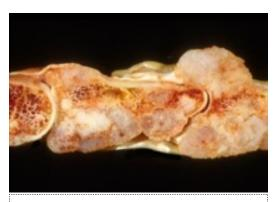

Figure 3. Enchondroma exhibiting a nodular, encapsulated, well circumscribed, lobulated appearance [12].

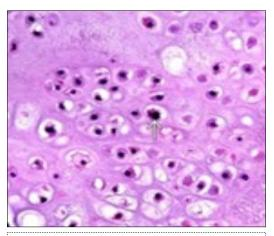

Figure 5. Enchondroma enunciating lobules of uniform cartilaginous cells with regular, centric nuclei and absence of mitosis [13].

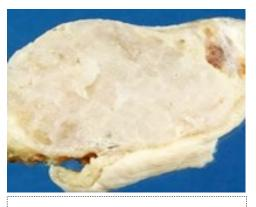

Figure 2. Enchondroma delineating a glistening, grey/white cut surface with an encapsulated, well circumscribed tumour [11].

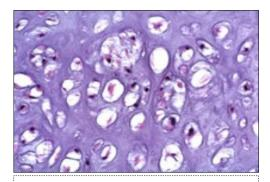

Figure 4. Enchondroma depicting lobules of hyaline cartilage with vacuolated cells and eccentric nuclei [12].

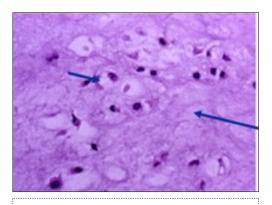

Figure 6. Enchondroma exemplifying lobules of hyaline cartilage composed of enlarged, vacuolated cells with uniform nuclei. Focal calcification is absent [14]





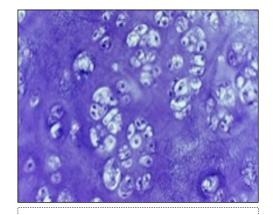

Figure 7. Enchondroma enunciating lobular hyaline cartilage with constituent vacuolated chondrocytes an uniform nuclei [15].

Computerized tomography (CT) can be suitably adopted for discerning mineralization of bone matrix and continuity of bone cortex.

Magnetic resonance imaging (MRI) can detect features indicative of aggressive and destructive neoplasms. Potentially malignant neoplasms are enlarged with significant proportions of un-mineralized component, thinning of adjacent bone cortex and enhanced activity upon bone scan[7,8]. Additionally, features such as progressive destruction of chondroid matrix due to an expansive, non-mineralized component, gradually evolving lesion with accompanying pain or an expansible soft tissue tumefaction indicate malignant metamorphosis within an enchondroma.

Magnetic resonance imaging (MRI) of an enchondroma depicts a reduced signal intensity upon T1 weighted imaging along with lobular tumour configuration. Reciprocal, high-intensity modifications appear upon T2 weighted imaging. Peritumoural oedema is absent [8,9].

Peripheral and spatial image enhancement is observed upon gadolinium contrast imaging. Enchondroma can be suitably differentiated from a bone infarct upon computerized tomography and magnetic resonance imaging [8,9].

Periostin is a stromal-related protein and is

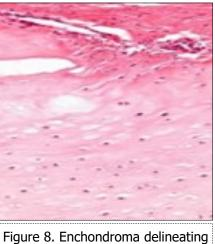

Figure 8. Enchondroma delineating hyaline cartilaginous cells with vacuolated cytoplasm and uniform nuclei [16].

absent in enchondroma. In contrast, alpha-methylacyl-CoA racemase (AMCR) is a mitochondrial and peroxisomal enzyme which is discerned in a majority of enchondromas[8,9].

Therapeutic Options

Conservative management is optimal for benign, asymptomatic bone neoplasms. Curettage and bone grafting is recommended for treating symptomatic, aggressive, non-malignant bone neoplasms[8,9].

Surgical resection may be suitably adopted although employment of either a preliminary or delayed surgical intervention is accompanied by similar treatment outcomes. Inadequate surgical resection may be followed by localized tumour reoccurrence[8,9].

Non surgical treatment of bone lesions can decimate bone structure and integrity. Possibility of occurrence of pathological fracture enhances with magnitude of lesion. Tumefaction exceeding > 2.5 centimetres magnitude, appearing within weightbearing bones or incriminating an excess of >50% of cortical diameter demonstrate an enhanced probability of fracture. Delayed surgical intervention following fracture union is associated with extended immobilization[8,9].

Solitary enchondroma is essentially a self-limited lesion. Curettage and bone grafting is exceptionally followed by tumour reoccurrence.



Freely Available Online

However, enchondroma confined to long bones is associated with enhanced tumour reappearance. Benign enchondroma of long bones may demonstrate localized tumour reoccurrence following surgical extermination[8,9].

References

- 1. Biondi NL, Varacallo M" Enchondroma" Stat Pearls International Treasure Island, Florida 2020.
- 2. Hakim DN, Pelly T et al" Benign tumours of the bone: A review" J Bone Oncol 2015 ;4(2):37-41.
- Mulligan ME" How to Diagnose Enchondroma, Bone Infarct, and Chondrosarcoma" Curr Probl Diagn Radiol 2019;48(3):262-273.
- Pansuriya TC, van Eijk R, d'Adamo P et al" Somatic mosaic IDH1 and IDH2 mutations are associated with enchondroma and spindle cell hemangioma in Ollier disease and Maffucci syndrome" Nat Genet. 2011;43(12):1256-61.
- 5. Bierry G, Kerr DA et al" Enchondromas in children: imaging appearance with pathological correlation" Skeletal Radiol 2012 ;41(10):1223-9.
- Zhou X, Zhao B et al" The management and surgical intervention timing of enchondromas: A 10-year experience" Medicine (Baltimore) 2017 ; 96 (16):e6678.
- Amary MF, Damato S et al" Ollier disease and Maffucci syndrome are caused by somatic mosaic mutations of IDH1 and IDH2" Nat Genet. 2011 ;43 (12):1262-5.
- Sassoon AA, Fitz-Gibbon PD et al" Enchondromas of the hand: factors affecting recurrence, healing, motion, and malignant transformation" J Hand Surg Am. 2012 ;37(6):1229-34.
- Jeong W, Kim HJ" Biomarkers of chondrosarcoma" J Clin Pathol 2018;71(7):579-583.
- 10. Image 1 Courtesy: Science photo library
- 11. Image 2 Courtesy: Webpathology.com
- 12. Image 3 and 4 Courtesy: Pathology outlines
- 13. Image 5 Courtesy: Science direct
- 14. Image 6 Courtesy: Tumour surgery.org
- 15. Image 7 Courtesy: Orthobullets.com
- 16. Image 8 Courtesy: Wikipedia

